# Osteogenesis Imperfecta: A Guide For Nurses



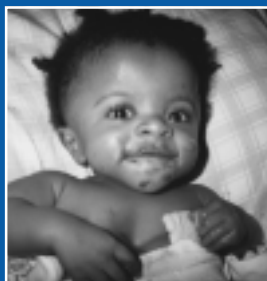

OSTEOGENESIS  
IMPERFECTA

**OI**  
FOUNDATION

---

# **Osteogenesis Imperfecta: A Guide for Nurses**

---

*First Edition  
September, 2003*



Copyright © 2003, Osteogenesis Imperfecta Foundation, Inc.

Printed in the United States of America.

Project Manager: Mary Beth Huber  
Interior Design and Typesetting by Bill Bradner.  
Cover Design by Ellen Dollar.

## **Acknowledgements**

The OI Foundation is grateful to Judy Hartman, RN, BSN, MHS, for serving as editor and coordinating the work of the nurses and allied health professionals who participated as advisors, section authors and reviewers.

### **Editor:**

Judy Hartman, RN, BSN, MHS  
Nurse Manager  
Center for Metabolic Bone Disease and Molecular Research  
Shriners Hospitals for Children – St. Louis

### **Contributing Authors:**

Karen Clements, RN  
Care Coordinator  
Shriners Hospital for Children – St. Louis

Denise Etris, RN, BA  
Information & Resource Specialist,  
Osteogenesis Imperfecta Foundation

Ann Franken, RD  
Assistant Director of Nutritional Services  
Shriners Hospital for Children – St. Louis

Jana Hauk, RN, BSN  
Operating Room Staff Nurse  
Shriners Hospital for Children – St. Louis

Mary Beth Huber, MA  
Information & Resource Director  
Osteogenesis Imperfecta Foundation

Michelle Hofhine, RN  
Accredited Home Health Care Pediatric Nurse Specialist  
and parent of a child with OI

**Contributing Authors (cont'd):**

Anne D. Letocha, MSN, CRNP  
Research Nurse Practitioner  
Bone & Extracellular Matrix Branch  
National Institute of Child Health & Human Development  
National Institute of Health  
Department of Health & Human Services

Tracy Przybylski, CPT  
Director of Physical Therapy  
Shriners Hospital for Children – St. Louis

Lisa VanDerAhe, RN  
Charge Nurse, Post Anesthesia Care Unit  
Shriners Hospital for Children – St. Louis

Gayle Young, MSW, LCSW  
Director of Care Coordination  
Shriners Hospital for Children – St. Louis

**Reviewers:**

Michael Whyte, MD  
Peter Byers, MD  
Joan Marini, MD, PhD  
Judith Driscoll, RN, M.Ed, MSN  
Ellen Dollar, BA  
Frances Dubowski, RN  
Carole Hickman, RN, CPNP  
Diane King, RN, MS  
Patricia Kipperman, OT  
Donna Leary, RN, MS, CNA, CHAM

# Osteogenesis Imperfecta: A Guide for Nurses

## Table of Contents

Introduction .....	1
Basic Facts .....	1
Types of OI .....	3
Diagnosis .....	5
Diagnostic Process .....	5
Physical Exam .....	6
Testing .....	6
Standard Treatments .....	8
Educating the Family of a Newly Diagnosed Patient .....	9
Neonatal and Nursery Care .....	10
Handling Suggestions .....	11
Feeding .....	12
Bedding .....	12
Positioning .....	12
Preparing for Discharge from the Hospital .....	12
Primary Care .....	13
Children and Teens .....	13
Transition to Adult Care .....	14
Adults .....	15
Nutrition .....	16
Medical Procedures .....	16
Assessing the Patient with OI .....	16
Immunizations .....	17
Obtaining a Blood Pressure .....	18
Performing Venipuncture and Inserting IV's .....	19
CPR .....	20
Physical and Occupational Therapy .....	20
Emergency Department Care .....	21
General Guidelines .....	21
Acute Fracture Care .....	22
Pain .....	22
Other Conditions Secondary to OI .....	23
Child Abuse Allegations .....	24

Surgical Services .....	24
Anesthesia .....	24
Transferring the Patient .....	25
Positioning the Patient .....	25
Intubation .....	25
Rodding .....	26
Specific Recommendations for the Recovery Period .....	26
Genetic Basis and Diagnostic Testing for OI .....	27
Genetics .....	27
Diagnostic Testing for OI .....	29
Testing for Risk of Recurrence .....	31
Prenatal Testing .....	31
Research: Experimental Treatments .....	32
Bisphosphonates .....	32
Bone Marrow Transplant .....	32
Gene Therapy .....	32
Growth Hormone (rGH) Therapy .....	33
Social Services .....	33
Transportation .....	34
Car Seats .....	34
Transporting a Child in a Cast .....	35
Other Equipment .....	36
Travel by Airplane .....	36
Public Transportation .....	36
Air Bags .....	37
Legal Responsibility .....	37
Appendix 1: Quick Tips: Caring for the Patient with Osteogenesis Imperfecta .....	38
Appendix 2: Sillence Classifications of OI .....	40
Appendix 3: Glossary .....	41
Appendix 4: References & Resources .....	44
Appendix 5: Resources from the OI Foundation .....	47

## Introduction

For people with osteogenesis imperfecta (OI), interacting with the health care system can be complicated and time consuming. Frequently, people with OI require the services of several health care providers in settings that include the physician's office, an outpatient clinic, the emergency department or hospital, or a medical research facility. At each location, the nurse plays an important role in caring directly for the patient as well as in providing patient and family education about OI. Because optimum management of OI is achieved through a multi-disciplinary team approach, it often becomes the nurse's role to facilitate care coordination and transitioning needs.

In recent years, a great deal of new knowledge has been derived from worldwide interest in bone and genetic research. This progress is changing many aspects of our understanding of OI and expanding treatment options. Because OI is a rare disorder many nurses may not have cared for an affected child or adult and are only familiar with textbook descriptions. This booklet provides both an introduction to OI and serves as a reference tool for nurses.

## Basic Facts

Osteogenesis imperfecta, also known as brittle bone disease, is a genetic disorder of connective tissue characterized by bones that fracture easily, often from little or no apparent trauma. **It is highly variable in severity from patient to patient** ranging from very mild to lethal. In addition to fractures, people with OI often have muscle weakness, joint laxity, skeletal deformities and other connective tissue problems.

The prevalence of OI is approximately 1 in 20,000, including patients diagnosed after birth. OI occurs with equal frequency among males and females and among all racial and ethnic groups. Patients with OI have the full range of intellectual capabilities as seen in the general population. There is nothing inherent in the disorder that affects cognitive abilities. Life expectancy varies according to the underlying severity of the disorder and ranges from very brief (Type II OI) to average. Medical treatment for OI is increasingly understood.

Patients with osteogenesis imperfecta usually have a faulty gene that instructs their bodies to make too little type I collagen or poor quality type I collagen. (Type I collagen is the protein "scaffolding" of bone and other connective tissues.) Inheritance, in nearly all cases,



follows an autosomal dominant pattern, although sporadic cases are common. When there is no family history of OI, OI is caused by new dominant mutations.

Patients are often knowledgeable about their health status and problems associated with OI. Accordingly, the opinions, requests, and instructions of adult patients and parents of children with OI should be respected.

Depending on the severity of OI, the following characteristics may be seen.

- Skeletal deformity.
- Short stature — Growth impairment is severe in 100 percent of those individuals with Type II and Type III OI, moderate in those with Type IV, and relatively less in those with Type I.
- Muscle weakness.
- Ligamentous laxity.
- Smooth, thin skin.
- Triangular face.
- Dental manifestations - Dentinogenesis imperfecta (DI) is present in about 50 percent of patients with OI. Deciduous teeth are usually more severely affected than permanent teeth.
- Blue sclera – Approximately 50 percent of people with OI have blue, purple or gray-tinted sclera.
- Respiratory complications – Lung complications such as pneumonia represent a significant cause of death for those with Type II and III OI. Pneumonias are seen in children and adults and cor pulmonale, a type of heart failure, is seen in adults.
- Cardiac complications – Mitral valve prolapse (laxity) is seen, but not as common as in some other connective tissue disorders.
- Hearing loss – Frequent.
- Thermal instability – Slightly higher than normal body temperature; sensitivity to heat and cold; excessive sweating; pseudo-malignant hyperthermia after anesthesia.

- Blood vessel fragility – Patients may exhibit easy bruising, frequent nosebleeds, and in a small number of patients profuse bleeding when injured.
- Neurologic manifestations – Basilar Invagination of the skull, hydrocephalus, and syringohydromyelia of the spinal cord may be seen in patients with the more severe forms of OI.

## Types of OI

In 1979 Sillence and others devised a classification scheme that divides OI into four types based on clinical, radiographic and genetic distinctions. **Features of OI vary not only between types but within each type, as well.** Patients with OI may present with some but not all of the clinical features. Children and adults with milder OI may have few obvious signs. Some patients appear to have characteristics of several types. Patients may walk unassisted or could require the assistance of walkers, crutches, or braces, or be wheelchair dependent. All types of OI may include dentinogenesis imperfecta (DI) and varying degrees of blue sclera. The frequency of fractures may decrease after puberty. An increase in fractures may be seen in women following menopause and in men in later life.

While the Sillence Classification is part of the commonly accepted language of OI, nurses are urged to look beyond type alone. The key to optimal care is to be aware of the patient's specific symptoms and capabilities and to treat each patient individually. See *Appendix 2: Sillence Classifications of OI* for a summary of information about the types of OI.

**Type I:** Mildest form of the disorder. Manifests with relatively few fractures, minimal limb deformities, blue sclera and high incidence of hearing loss. Stature may be average or slightly shorter than average for the unaffected family members. Hearing loss onset is primarily in young adulthood, but may occur in early childhood. Some patients have few fractures or obvious signs of OI. Some patients experience multiple fractures of the long bones, compression fractures of the vertebrae, and have chronic pain. DI may or may not be present. Life expectancy seems to be normal.

**Type II:** Most severe form; features severe osteoporosis. Infants are frequently premature or stillborn and are small for gestational age. Multiple fractures in the womb lead to bowing and shortening of the long bones at birth. The head is large for body size, with severe under-mineralization. The rib cage is small and narrow and palpation of the rib cage reveals “beading” from calluses due to rib fractures *in utero*. Sclerae are almost uniformly dark blue/gray. In the newborn period, it can be difficult to distinguish between Type II and severe Type III OI. Infants with Type II usually die in the immediate postnatal period from respiratory and cardiac complications. Rare cases of infants surviving into childhood have been reported.

**Type III:** Most severe type for those patients who survive the perinatal period. Multiple long bone fractures may be present at birth, but without the severe thoracic deformity seen in Type II OI. Frequent fractures of the long bones, tension of muscle on soft bone and disruption of the growth plates lead to bowing and progressive deformity with short stature. Marked short stature, kyphoscoliosis, compression fractures of the vertebrae, and pectus carinatum or pectus excavatum occur frequently. The head is large for body size. Sclera may be white, or tinted blue, purple or grey and dentinogenesis imperfecta may be present or absent. Patients with Type III are generally diagnosed at birth due to multiple fractures. Many patients with Type III use wheelchairs or other mobility aids. Some are independent ambulators within the home. Use of assistive devices to independently perform activities of daily living is common. Surgery may be required to support and straighten bowed limbs. Life span may be somewhat reduced. While some individuals are living into their 60’s and 70’s, there appear to be clusters of mortality due to pulmonary complications in early childhood, teens and 30’s-40’s.

**Type IV:** Moderately affected, with the diagnosis possibly made at birth but more frequently later because the child may not fracture until he or she is ambulatory. Bowing of the long bones is present to a lesser extent than in Type III. Patients have moderate to severe growth

retardation, which is one factor that distinguishes them clinically from Type I OI. Scoliosis and ligamentous laxity may also be present. Dentinogenesis imperfecta may be present or absent. Although the Sillence classification indicates that patients have white sclera, blue sclera have also been seen. Type IV OI can range in severity from similar to Type I to resembling Type III. Life span is not affected.

Recently, researchers have reported additional types that do not involve a defect of type I collagen. Clinically, these patients are similar to Type IV OI. Additional radiographic or histologic data is required to diagnose Types V and VI.

**Type V:** Moderate in severity, and similar to Type IV, but also characterized by large hypertrophic calluses that develop at sites of fractures or surgical procedures. Calcification of the membrane between the radius and ulna restricts forearm rotation.

**Type VI:** Extremely rare, moderate in severity and only identified through bone biopsy.

## Diagnosis

### ***Diagnostic Process***

The diagnostic process may include:

- Physical exam
- Medical history – including pregnancy and childbirth information
- Family history
- Bone density testing
- X-rays
- Collagen (protein) testing using a skin biopsy
- Molecular testing
- Blood and urine tests to rule out conditions other than OI

## **Physical Exam**

The physical exam includes assessment for abnormalities in:

- Skull formation
- Fontanel closure
- Head circumference
- Facial shape
- Scleral hue
- Dentition
- Hearing
- Chest shape
- Shape of spine, presence/degree of scoliosis and kyphosis
- Shape of long bones
- Segment measurements (upper and lower extremities)
- Height/length (compared to non-affected children)
- Body proportions
- Bruising/scarring
- Joint mobility
- Development (physical and cognitive)

Some characteristics are age dependent. Hearing loss may not be apparent in infancy or childhood. Bone deformity may not be present in an infant or young child with mild disorder. Pale blue sclera is normal up to 18 months of age. Intense scleral hue and its presence past two years of age can suggest the need for further evaluation for OI. While tinted sclera is a characteristic of OI, it is important to note that only some patients exhibit blue sclera. See *Appendix 2: Sillence Classifications of OI* for additional information.

## **Testing**

The following is a summary of key points related to testing for OI. For a more detailed explanation, see the section *Genetic Basis and Diagnostic Testing for OI*.

**Blood and Urine Tests:** Used to rule out other diagnoses such as rickets or hypophosphatasia. Blood

tests other than DNA analysis are not conclusive or diagnostic for OI.

**Radiography:** Typically reveals osteopenia (low bone density), fractures (new, subclinical, or old healing), bowing of long bones, vertebral compressions, and wormian bones of the skull. In some children and adults with mild forms, these alterations may be difficult to identify.

**Dual Energy X-ray Absorptiometry (DEXA):** Also referred to as a bone mineral density test. An adjunct test useful when compared to age and sex matched peers using z- scores for children and t-scores for adults. Some machines require special software to test children. Short stature individuals can give deceptively low values. Scores obtained from different machines usually cannot be statistically compared.

**Collagen Testing (Skin Biopsy):** Requires a small skin sample taken from the arm, leg or foreskin (during circumcision). Cells are grown in a culture medium and analyzed for defects in quantity or quality of collagen protein that they synthesize. Approximately 85 percent of people with OI will have a positive (abnormal) skin biopsy result. Fifteen percent of cases diagnosed clinically and radiographically as having OI will have a negative skin biopsy result (typically in milder cases). Results available in 6 weeks to 3 months.

**DNA Analysis:** Allows identification of a specific mutation in a person's type I collagen genes that causes OI. Blood or skin sample can be used for this analysis. Cord blood obtained at delivery can also be saved for testing. The precise proportion of people with OI who have abnormalities detected is not certain, but is probably similar to that for protein (collagen) testing. Results may take longer than 3 months.

**Prenatal Testing:** Often requested when OI is present in one of the parents or in a sibling. If the mutation in DNA is known, DNA from the fetus can be obtained by chorionic villus sampling (**CVS**) or by amniocentesis. Protein studies can be done using cultured chorionic villus cells, but not amniocytes.

**Ultrasound** examination of the fetus can detect Type II OI at about 14-16 weeks gestation and Type III OI at about 18-20 weeks. Other forms of OI may be detectable if there are intrauterine fractures.

**Testing for Recurrence Risk:** Families with one affected child are often concerned about the possibility of recurrence and should be referred for genetic counseling. Once a specific OI-causing mutation is identified, further genetic testing becomes increasingly possible. With one affected parent, the risk of having an affected child is generally about 50 percent with each pregnancy. After one affected child born to unaffected parents, the recurrence risk is 2-5 percent.

### **Standard Treatments**

Because there is no cure for OI, the management or treatment of OI currently focuses on minimizing fractures and maximizing mobility and independent function. Aggressive rehabilitation is an important part of treatment for most types of OI. Prolonged immobilization can further weaken bones and can lead to muscle loss, weakness and fracture cycles. Many orthopedists prefer to treat fractures with short-term immobilization in lightweight casts, splints, or braces to allow some movement as possible post fracture.

Rehabilitative treatment including physical therapy and exercise is receiving increasing emphasis in the management of OI in children and adults. Goals include improving cardiovascular function, prevention or reduction of problems associated with misalignment of hips, knees, ankles, and development of peak bone mass. The need for exercise starts in infancy and continues throughout life. Various orthotics to support ankles, knees, and wrists are often necessary. Braces may also be part of a treatment program.

Swimming and water therapy have been shown to be not only enjoyable but of benefit to children and adults with OI.

Orthopedic surgical treatments may include the insertion of rods in the long bones of the arms and/or legs to control fractures and improve deformities that interfere with function. See *Rodding* under *Surgical Services* for additional information. Spinal surgery is sometimes necessary to correct scoliosis or prevent it from worsening.

Treatment with fluoride, calcitonin, vitamin D and high doses of calcium has generally been judged as ineffective for osteogenesis imperfecta. Increasingly, bisphosphonates are being administered “off label” (not FDA approved use) to adults and children with OI. Both positive and negative aspects of treatment have been reported. See the section *Research: Experimental Treatments* for additional information. Bisphosphonates in OI should be administered in a clinical research protocol, or under the care of a physician experienced in their use.

## **Educating the Family of a Newly Diagnosed Patient**

Most parents of a child with osteogenesis imperfecta (OI) can report exactly where and when they first learned about their child’s diagnosis. The quality and quantity of information and the manner in which it was given profoundly affected the parents, the child, and the whole family for years to come. Often this task becomes a nurse’s responsibility. A sensitive, accurate, and hopeful presentation of information can help foster a sense of partnership between the health care providers and the family and avoid misunderstandings. Ongoing communication with families will be necessary due to the large amount of information. Learning that one’s child has a genetic disorder can be a shocking and confusing time for the parents and extended family.

Parents need to be reassured that nothing they did prior to or during pregnancy caused OI. They need to be reassured that OI does not affect a child’s ability to think and learn. With some adaptations in the physical environment, children who have OI go to school, make friends, grow up, and have families and careers of their own.

If the person receiving an initial diagnosis is an older child, teenager or young adult, counseling about life style changes and precautions for avoiding fractures may be necessary. Teens and adults also will benefit from information about the genetics of OI or a referral to a genetic counselor.

In addition to the need for information, there is an ongoing need for emotional support for patients of every age and their families. Teens and the newly diagnosed young adult may be in particular need of this support.

Nurses need to reassure parents and patients with OI that, although this is a rare disorder, there are physicians and therapists in many parts of the country who are experienced in the care of people with OI and progress is being made with surgical, medical, and rehabilitative



treatment. Nurses can also reassure those who are new to OI that most families quickly develop a broad understanding about the disorder and become experts in caring for their affected family member.

Coping with and adjusting to having a child diagnosed with OI can be stressful for families. It is normal for families to go through the stages of grief (denial, anger or resentment, bargaining, depression and finally acceptance). Families will continue to experience these feelings at different stages during their child's life. Nurses can encourage families to express their thoughts and assure them that their feelings of disappointment, anger and sadness are normal. It is also important to help families find support for coping with their feelings. A referral to family social services may be helpful.

Accurate information about osteogenesis imperfecta is important. The Osteogenesis Imperfecta Foundation's Information on Request service, by telephone (1-800-981-2663) or e-mail ([bonelink@oif.org](mailto:bonelink@oif.org)), is available to provide information to physicians, nurses, other health care providers and family members. Books, brochures, videos and other resources are also available. Health care professionals should not hesitate to contact the OI Foundation and should encourage parents and adults with OI to do so as well. (See Appendix 5 for resources available from the OI Foundation.)

While the Internet can be a convenient resource, some web sites and "chat rooms" contain inaccurate information. Health care professionals working with families should guide them to Internet sites that provide reliable information. Information on the Osteogenesis Imperfecta Foundation website at [www.oif.org](http://www.oif.org) is reviewed by their medical advisory council. This web site also provides information about support groups and chat rooms. Networking with other families struggling with similar issues can be a source of support.

Nurses should encourage parents to seek professional help if they seem to be overwhelmed or excessively sad or angry.

### **Neonatal and Nursery Care**

Although nurses who work in neonatal intensive care units and nursery departments have experience caring for very small and fragile infants, there are certain medical concerns to consider when caring for the infant with OI. The infant may have an unusually soft skull, startle very easily, and have deformity and fractures in various stages of healing.

## ***Handling Suggestions***

- All movements should be slow, methodical and gentle.
- Never push, pull, twist, bend, apply pressure or try to straighten arms or legs.
- Infants with OI **should not** be picked up under the axillae or around the rib cage because this can cause rib fractures.
- The head and trunk should be supported with one hand while the other hand supports the buttocks.
- Keep fingers spread apart to provide a wider base of support and an even distribution of support pressure.
- When lifting or turning the baby for feeding, dressing or diapering, apply support to the broadest possible area. One safe and effective way is to slide one hand underneath the child's buttocks to the back with some support under the head. Place the other hand on the chest and abdomen "sandwiching" the baby between the two hands.
- When diapering the baby, do not lift the baby by the ankles (as this could result in a fracture). Slide your hand under the buttocks to lift the baby to remove/replace the diaper.
- Infants with fractures may be immobilized with a cast or splint to reduce motion and provide stabilization. Such infants must not be placed prone on their stomachs because suffocation can occur.
- Care should be taken when changing dressings and bedding to protect the infant's arms, wrists and fingers.
- When dressing the infant, bring garments over the limb; do not pull the limb through the sleeve or pants leg. Pulling, twisting or getting caught in clothing can cause fractures.
- It is important that babies with OI receive affection and are held and touched by parents and other caregivers.

*See Appendix 1: Quick Tips: Caring for the Patient with Osteogenesis Imperfecta for additional information.*

## ***Feeding***

Infants with OI can be poor feeders. Some babies display a weak sucking reflex and may require small, frequent feedings. The combination of small stature, feeding problems, and slow growth may be mistaken for failure to thrive.

Breast milk is an excellent source of calories for virtually all infants including those with OI. Breast-feeding can create a special bond between the mother and child. Babies with all but the most severe forms of OI should be capable of being breast-fed. However, those with the most severe forms of OI may have breathing difficulties that interfere with the ability to suck. Rapid respirations can predispose to aspiration. If the baby is not able to breast-feed, the mother may opt to pump breast milk and feed the child breast milk from a bottle.

The same care should be taken in holding and positioning the infant for feeding as for other activities. When feeding the infant, the mother should be especially careful to avoid having the baby positioned with an arm behind the back or a leg pressed against the mother's body in such a way as to put pressure on it at an abnormal angle so as to avoid fracture.

Burping should be done very gently to reduce the chance of fractures, especially of the ribs. Soft taps, possibly with padding over the hand, are recommended. To pick up the infant for burping, lay the baby on his/her back while the caregiver bends over to pick up the infant. The caregiver's shoulder should very gently touch the baby at which point the infant is supported under the back and positioned on the shoulder as the caregiver moves up and backwards. Gently rubbing the baby's back while taking gentle bouncing steps may also be beneficial.

## ***Bedding***

A standard crib mattress is most suitable for the baby with OI. Waterbeds and soft bedding should never be used.

## ***Positioning***

Infants who spend an extended period of time in the nursery should be repositioned regularly. The unusually soft skull can be flattened from prolonged time in any one position. Occasionally a gel pad is necessary to protect the back of the skull. Rolled blankets or sheets or soft foam wedges can support side lying. Rib fractures, a deformed chest, etc., will preclude placing the baby in the prone position (on the stomach).

## ***Preparing for Discharge from the Hospital***

Parent education should include explanation and demonstration of

the procedures for holding, lifting, diapering, and general infant care. The return demonstration will ensure that the parents are comfortable with each skill. If possible demonstrate these skills to other family members and friends who will be assisting in caring for the child at home. Reading material such as the brochure *Caring for Infants and Children with OI*, available free of charge from the OI Foundation, should be given to the family.

Because new fractures are to be expected, parents should also receive training in conjunction with the orthopedic surgeon in how to recognize a fracture and how to protect the injured body part while traveling to the hospital or clinic. A letter on hospital letterhead, stating that the child has been diagnosed with osteogenesis imperfecta, can facilitate obtaining appropriate care if the family returns to the Emergency Department or needs to seek treatment at a different facility.

Parents will need to acquire a **car seat** that, in some cases, will also be used as a **baby carrier**. A contoured foam insert may be needed to provide a good fit. See *Transportation* for details regarding car seats.

Parents should be advised to choose **clothing** with wide openings that allows them to slide the garment over the baby's arms or legs without pulling the limbs. Clothing without ribbons, buttons, pockets and ruffles is also safer for the baby.

Discharge planning should include referral to a local OI support group or contact with another family of a child with OI (with their approval). Referrals also should be provided to a pediatrician, a pediatric orthopedist, a physical therapist, and other services in the community that offer treatment and support for children with OI.

## Primary Care

### ***Children and Teens***

In addition to specialized care provided by pediatric specialists such as orthopedic surgeons, pulmonologists and endocrinologists, children with OI must receive primary pediatric services to maintain health and prevent illness. The primary care provider is an important resource for healthy living and preventive care as well as for common acute illnesses not directly related to the child's OI such as otitis media, strep throat, etc.

The primary care staff needs to work closely not only with the child and family but also with the orthopedic surgeon, physical and occupational therapists, and OI clinic or research facility, as appropriate. Multi-disciplinary care is paramount for optimal outcomes. The primary care provider may be asked to provide referrals and recommendations to specialists and may also need to make recommendations for the patient's physical limitations in activities both at school and in other settings. It should be recognized that parents and older children with OI become knowledgeable about OI and the special accommodations or limitations that may be needed.

Patients with OI should be seen by a primary care provider regularly, just as any other patient of the same age. **Healthcare providers caring for infants and children in the primary care setting should be aware that osteogenesis imperfecta is a highly variable disorder** ranging from very mild to very severe. The OI Foundation can provide considerable reference material to caregivers ([www.oif.org](http://www.oif.org)). Some children with the mild form of the disorder may have few fractures whereas those with a more severe form fracture frequently. Some children are not able to stand independently for measurements of stature and may need to be measured lying down. Pressure should not be applied to bowed legs in an attempt to straighten limbs for measurement. The child may lag behind his/her peers in physical development and may not crawl or walk independently without intervention from physical therapy. See the *Physical and Occupational Therapy* section for additional information. The patient may instinctively develop alternate methods of locomotion, such as commando crawling or scooting.

Hearing impairment may be present. The patient may wear hearing aids and require more structured communication.

Referral to a pediatric dentist is especially important for patients with OI who may also have manifestations of dentinogenesis imperfecta.

Despite the wide-ranging effects of OI on multiple body systems, parents and children need information on normal child health and safety issues. Information should be tailored to the patient and family's specific situation. Always consider the patient's age and level of function, not size, when providing information or guidance. Occupational and physical therapists can be quite helpful with providing suggestions for adaptations and accommodations for patients with OI.

### ***Transition to Adult Care***

Transition to adult medical care may be difficult for patients who have received frequent, highly specialized care from pediatric specialists

and children's hospitals. Families often have developed strong bonds with nurses, assistants, physicians, therapists and other health care providers. Patients may have concerns about insurability, future care with new health care providers, etc. However, transition to adult care can occur successfully for patients with OI if the process is carefully coordinated and is initiated well before the patient outgrows a system or provider.

- Encourage the older child to be his/her own advocate: to speak to healthcare providers directly and provide accurate information about his/her own medical history.
- Provide the family with a referral list of physicians in the community who are familiar with OI.
- Obtain signed "authorization to release information" forms so complete medical records can be sent to new healthcare providers.
- Be aware of insurance requirements and work with family to facilitate transition between insurance carriers.

### **Adults**

Ongoing primary care is essential for the adult. Presence of a chronic disorder does not preclude the patient from experiencing unrelated health problems. Patients with OI should receive care that follows the same guidelines for routine assessments as other patients. Childbearing and sexuality issues need to be addressed by the adult health care provider, as with any other patient, while also considering the diagnosis of OI. Women with OI should receive the full spectrum of well-woman care.

The adult healthcare provider should understand that no two individuals with OI are exactly alike and not all patients will have the same complications or secondary signs of the disorder. In adults after puberty, the fracture rate usually decreases as a consequence of hormonal and other metabolic changes affecting collagen and bone. Other medical problems related to the basic collagen defect, such as tendon, muscle and joint problems, may assume more importance. Later life fractures may become more frequent especially in women after menopause. Maintaining bone density is a primary concern for men and women. Recurrent dismissal of symptoms as simply an aspect of OI may lead to diagnostic errors.

All patients should be counseled to maintain a healthy lifestyle, which would include not smoking (or quitting if they currently smoke), exercising safely within the spectrum of their abilities, and eating a healthy, well-balanced diet. Often, swimming and other low-impact recreational

activities performed with appropriate cautions are ideal for the patient with OI. Physical therapy may be ordered to assist in developing a targeted exercise program. Obesity should be avoided to maintain general overall health and reduce the amount of weight on the compromised bones.

## **Nutrition**

Children and adults with OI should be advised to eat a balanced diet, which includes a variety of vitamins and minerals and is low in fat and added sugar. Excessive weight gain should be avoided to reduce stress on compromised bones, lungs, and heart. Extra calcium does not reverse the collagen defect that causes OI and could lead to a kidney stone. However, adequate calcium and vitamin D is necessary to optimize bone mass and prevent bone loss. Patients taking bone-altering medications may need supplemental calcium if dietary intake is insufficient, but a calcium supplement should be used only under the advice of a clinician. Because RDA guidelines were developed for people of average height and weight, the required amounts of nutrients may vary for people with OI.

Constipation is a problem for some patients. Eating a high fiber diet, drinking plenty of water and other fluids (particularly for those patients prone to excessive perspiration), and physical activity may help reduce constipation. Medications may also be ordered to alleviate the symptom.

Some infants may show slow weight gain. Some toddlers and children with OI who are short in stature may eat very little at any one time, which could be mistaken for failure to thrive.

## **Medical Procedures**

Previous experience can help dictate the best way to perform medical procedures for a patient. Parents, older children, and adults with OI and the primary care nurse are all resources for this information. The diversity of patients with OI makes it difficult to generalize and necessitates the use of multiple options for procedures.

### ***Assessing the Patient with OI***

In addition to the information required in a medical history, the following information should be considered during the nurse's assessment.

- **Age** – Many individuals with OI have significant short stature and can be mistaken for much younger than their chronological age and intellect.
- **Head size** – Head size tends to be appropriate for age in persons with short stature so that there is the appearance of macrocephaly.
- **Eyes** – Assess for evidence of tinted sclera.
- **Hearing** – Assess for impairment that compromises conversations, safety, etc.
- **Teeth** – Assess for evidence of dentinogenesis imperfecta.
- **Drugs and supplements** – Inquire about prescription medications as well as any herbs, or dietary supplements. Some individuals receive drugs as participants in a research protocol.
- **Rods** – Since rodding surgery is a common treatment for people with OI, it is important to document the presence and location of rods. In some cases rods may interfere with MRI, DEXA, or CT studies or other radiology procedures.
- **Bleeding** – Some individuals with OI have a history of excessive bleeding. This is related to capillary fragility and may manifest itself in frequent nosebleeds, bruising and greater than normal bleeding during surgery. Drugs such as aspirin may contribute to prolonged bleeding time.
- **Respiratory Function** – Many individuals with the more severe forms of OI have a compromised respiratory system due to scoliosis, chest deformity or short stature. The compromise can be serious enough to impact activities of daily living and lower resistance to infection. Nurses are advised to be alert to the early stages of respiratory distress or respiratory failure to prevent a crisis from developing.

### ***Immunizations***

Patients with OI can and should receive all immunizations listed by the CDC immunization guidelines. “Chronic illness” is not a contraindication to immunization. However, logical precautions related to the patient’s physical condition should be considered. It is important for the health care provider to keep in mind that patients with OI bruise easily, have fragile skin and may fracture. Parents can help hold their



child when the healthcare provider administers immunizations. The patient should never be held in a position where a twist or sudden movement could fracture a limb. If possible, EMLA cream or other topical anesthetic should be applied prior to the immunizations. The use of combined vaccines greatly reduces the number of injections for the child. Children who have developed a severe fear of needles or medical procedures may require slight sedation prior to receiving an immunization to reduce the chance of fractures.

Patients with OI may have higher baseline temperatures and can develop a fever indicating a reaction to immunization. Parents should be counseled to use acetaminophen or ibuprofen as necessary to control the child's fever, as ordered by the clinician. Body size as well as age should be considered in choosing dosages.

Respiratory function may be compromised, and both adults and children are more susceptible to respiratory infection if there is thoracic deformity. Adults and older children with OI may be especially good candidates for the pneumonia vaccine. Flu shots also represent an option. Patients with OI should be encouraged to discuss these preventive measures with their primary care doctor.

### ***Obtaining a Blood Pressure***

Take caution when obtaining a blood pressure for the patient with OI.

- Guard against inflating the blood pressure cuff too tightly, because this could lead to bruising or fractures in patients with severe OI. **An automatic BP cuff with the pressure preset cannot be controlled and should not be used.**
- Avoid obtaining a blood pressure in an arm that has repeatedly fractured and/or has a bowing deformity, as the bone may be especially predisposed to fracture. The blood pressure may be obtained in the thigh for those patients with bilateral arm deformities.
- The blood pressure cuff size should be appropriate for the patient. Small stature adults may require the use of pediatric sized equipment.
- Young patients may tolerate the procedure best if a parent holds the child on his/her lap. This will also assist in keeping the child still. To reduce the child's anxiety, demonstrate the procedure on a stuffed animal or doll and explain to the child that you are going to give the arm a gentle "hug."

## ***Performing Venipuncture and Inserting IV's***

There are special considerations when performing venipuncture or inserting an IV on children and adults with OI. Veins may be small and fragile. Patients, particularly those with Type I OI, may bruise easily. The skin is soft and thin due to poor quality collagen, and there is the risk of causing a fracture. It is beneficial to listen to information provided by parents, older children and adults with OI who can identify sites of previous successful venipunctures.

Parents should be asked if they would like to be involved in immobilizing their child. If they decline, they may help distract and comfort the child. Warming blankets, if available, may help locate the small veins of infants and toddlers. On active infants and toddlers, use a blanket (papoose technique) to immobilize the child. Utilize neonatal or pediatric nursing staff assistance for difficult venipunctures.

- It is helpful to ensure that the patient is well hydrated the day before performing the venipuncture. Allow the patient to drink water the night before the test unless a scheduled test or surgery prohibits oral fluid intake.
- Reduce anxiety by offering a topical anesthetic such as EMLA or Ela-MAX cream to minimize discomfort.
- Tourniquets should be used with caution. Do not use a tourniquet if the patient has a current humeral fracture. Tourniquets may be used over either the sleeve of the shirt or a wrap of kerlex or coban. The manual blood pressure cuff could be used as a tourniquet on the patient with severe OI because it exerts a wider dispersal of pressure on the bone. The cuff should not be inflated over 80 mmHg.
- Minimize the length of time the tourniquet is in place.
- Do not pull on the extremity or bend it in an unnatural position. Any twisting motion or pressure can cause a fracture.
- The limb should be supported on a flat surface. The arm board should support the entire forearm so there is no pressure on the shaft of the ulna and radius. An arm board can be used to perform a venipuncture using a hand or foot vein. An arm board should not be used on a bowed extremity.
- Due to small veins, use the smallest needle size feasible to obtain the lab tests.

## **CPR**

Nurses should be aware of a patient's DNR status or "No CPR" order and should adhere to the rules of the institution when caring for any patient. As a lifesaving measure, CPR can be performed on patients with OI despite the possibility of higher risk of rib fractures. In one report, manual chest compressions (2-finger method) on an infant with Type II OI with multiple pre- and postnatal fractures did not result in new rib fractures as evidenced by serial chest radiographs (Sewell & Steinberg 2000). Adjust the force used for the compressions to achieve the desired depth in each situation. Children with OI will likely require less force than healthy children to achieve the proper compression depth.

When performing CPR on an adult patient with OI, the patient's chronological age should be used as a reference for the proper ratio of compressions to breaths, keeping in mind the size of the patient. Less force may be required to achieve desired compression depth.

## **Physical and Occupational Therapy**

Children with all Types of OI often have motor delay and can be assisted by developmental assessment through referral to rehabilitation professionals such as physical therapists, occupational therapists, and physiatrists. The increased risk of gross motor delay, caused by skeletal deformity and decreased strength and endurance, warrants early referral of children. Children with mild OI may only require occasional services. Child with Types III and IV OI will require more extensive assistance. Every effort must be made to provide the child with a means of independent mobility. Equipment recommendations may consist of bracing, walkers, or crutches for ambulation and ADL adaptive equipment. In the case of non-ambulatory patients, consideration will be made for manual or power wheelchair mobility. This is particularly important as the child enters school to facilitate age-appropriate social interaction.

The indication for continued rehabilitative treatment frequently persists later in life as well for strength and endurance training and post-fracture rehabilitation. Adults may need to work with a rehabilitation professional to develop an appropriate program that can be performed at home or at the local gym. Maintaining bone density, developing strength, expanding cardio-respiratory function, and remaining mobile are important goals for the therapy program for adults as well as children with OI.

The therapist must partner with parents and patients to set feasible and appropriate goals for formal physical therapy and/or for exercise

and recreational activities at home. Programs based on the individual's interests, that include activities that are enjoyable as well as beneficial, are more likely to be successful.

## Emergency Department Care

Patients with OI may have substantial experience with fracture management and orthopedic procedures due to ongoing medical and surgical needs. They are often very knowledgeable about their health status and problems associated with OI. Accordingly, the opinions, requests, and instructions of adult patients and parents of children with OI should be respected.

Keep in mind that children and adults with OI may also present to the Emergency Department with problems seen in the general population unrelated to OI and need to be evaluated as such.

### **General Guidelines**

A fall, head injury, accident, non-traumatic fracture or respiratory compromise may bring the OI patient to the Emergency Department. In these situations, the degree of injury may be more severe than typical for the degree of trauma. **When informed that a patient has been diagnosed with osteogenesis imperfecta, record this information prominently in the hospital chart.**

The nurse should also inquire if the patient has had rodding surgery. See *Surgical Services* for detailed information on rodding. Nurses need to take extra care when handling the patient's extremities or removing clothing from an extremity that has been rodded. Some rods interfere with radiology studies such as MRI, CT, and Dual Energy X-ray Absorptiometry (DEXA).

Caution should be taken when transferring a patient. Sudden pulling of limbs, neck or spine should be avoided. Never twist, bend, apply pressure or try to straighten a limb since some limbs cannot be straightened due to an existing deformity of the bone or contractures. Many patients have scoliosis that affects positioning. Parents, family members and older patients can provide guidance with appropriate alignment for the patient.

Parents should be allowed to stay with their child at all times while in the Emergency Department to comfort their child and help with transferring or positioning the child. This should include allowing the

parents to accompany the child into the examining room and Radiology Department.

Side rails of stretchers should be padded to prevent the child or small adult from slipping through an opening and to protect against injury. Always make sure the side rails of the hospital bed are secure. Use caution when tightening straps on a stretcher, applying splints, or using restraints so as to avoid fracture. Blankets and sheets should be kept loose and care should be taken when removing them to prevent catching the patient's fingers or toes in a fold of the blanket or sheet.

Medical equipment sized by age of the patient may not be appropriate for the patient with OI. Small adult or pediatric-sized equipment may be needed for some adult patients. Equipment for the head or face (such as an oxygen mask) is usually determined by age.

### ***Acute Fracture Care***

Bones affected by OI fracture easily and therefore the severity of a fracture is not always related to the level of trauma. No external sign of injury may be apparent. Soft tissue injury around a fracture is less likely because the bone usually cracks before the ligaments and tendons tear. The patient may experience a serious fall or accident with no fractures, or may unexpectedly fracture performing normal daily activities.

**Patients frequently experience micro fractures that are not visible on X-ray immediately following the injury.** Due to low bone density, possible non-displaced fracture, decreased soft tissue reaction, and bone deformity in some patients, the fracture may not be discernible. Follow-up X-rays one to two weeks post event may reveal the fracture due to the formation of callus. If a fracture is suspected due to pain, swelling, the patient's inability to use the limb (especially in a child), or the patient's or family's insistence of likely fracture, the limb should be treated as if it is fractured until follow-up X-rays are obtained. If the bone is indeed fractured, the patient will be much more comfortable with the limb immobilized. If a fracture is not diagnosed, a few days of immobilization should not cause permanent damage.

If an orthopedist is not immediately available, appropriate splinting techniques should be used to immobilize the affected limb until there is definitive orthopedic treatment. If the patient uses an orthotic device, it can often serve as an effective splint. Bone deformities require added consideration when immobilizing a fracture.

### ***Pain***

**It is a myth that patients with osteogenesis imperfecta feel**

**less pain than patients without OI.** If possible, the staff should minimize handling until after pain relief is administered. Do not hesitate to use splints and wraps to reduce motion of a painful limb and to minimize spasm. Adequate pain relief is paramount prior to any procedure, assessment, or X-ray.

### ***Other Conditions Secondary to OI seen in the Emergency Department***

Staff in the Emergency Department may also see patients with OI for respiratory and **cardiac** problems. Any adult with OI, but particularly those with Type III OI or those with short stature, may have compromised cardio-respiratory functions due to deformity of rib cage, scoliosis and kyphosis, rib fractures, pneumonia, etc. Patients may have heart valve abnormalities including aortic valve insufficiency, aortic aneurysm, mitral valve regurgitation and mitral valve prolapse. Medical therapy for mitral valve prolapse may include antibiotics to prevent rhythm abnormalities and valve infections.

Patients should be instructed to seek prompt treatment for **respiratory** infections and difficulty breathing. Due to the decreased chest volume, restrictive pulmonary disorder is commonly seen in severe cases of OI. Pulmonary complications can occur due to rib fractures, muscle weakness of the chest wall, heart valve disorders, chronic bronchitis or asthma. Respiratory complications including pneumonia represent a significant cause of death for those with Type II and III OI.

In adults with **basilar invagination of the skull base**, complications may occur with central (brain stem) respiratory control. Headache upon coughing may be an important clinical symptom.

Medical bracing of the ribs will not improve pulmonary function in adults. However, controlled oxygen therapy, BiPAP, inhaled bronchodilators for asthma, inhaled glucocorticoids, and antibiotic use for chronic bronchitis may be indicated.

Some patients have **hyperhydrosis** and may need significant fluid replacement. Otherwise, metabolic chemistries should be unremarkable if there is no dehydration.

**Medication dosages:** medicines should be **titrated to body weight, not age**, even in the case of the adult patient with OI.

**Kidney stones** are sometimes associated with OI and can cause hematuria and flank pain. OI is not related to a lack of calcium. High urine calcium levels are observed in some patients.

## ***Child Abuse Allegations***

The child with OI may present to the Emergency Department with a fracture that is more severe than the reported trauma. Thorough examination may reveal multiple fractures in various stages of healing. These signs are commonly taken as evidence of non-accidental injury or child abuse. Health care providers unfamiliar with OI may not recognize an undiagnosed case of OI. Medical professionals need to be aware that no particular type of fracture is typical or indicative of OI (Marlowe). Clinical features vary widely. Children with mild OI may have few obvious clinical features.

It has been estimated that 7 percent of children who have unexplained fractures have an underlying medical condition (Wardinsky). Other disorders that may include unexplained fractures include Ehlers-Danlos Syndrome, hypophosphatasia, and disorders of vitamin D metabolism. The physician and nurse should consider these uncommon conditions when a patient presents to the Emergency Department with fractures of uncertain cause.

Parents are advised to carry a letter from the child's primary care physician stating the OI diagnosis and provide hospital staff with this information. Such documentation should be prominently displayed on the patient's chart.

## **Surgical Services**

The surgical nurse should be aware of special needs of patients with OI to ensure safe and effective care. This care begins in the pre-operative setting by providing clear communication and reassurance to the patient and his/her family. Carefully listen to and address all concerns to optimize communication and the patient's clinical outcome. Signage indicating the diagnosis of OI should be placed on the patient's hospital chart, bed, wheel chair, etc. The surgical and post-surgical needs of the patient with a hearing impairment must also be taken into consideration.

## ***Anesthesia***

Some anesthesia risks are associated with patients with OI that distinguish them from the general population. Anesthesia personnel need to be aware of the susceptibility of fracture from movement, impact or stress. Alternative procedures for intubation, such as fiber optics inserted nasally, may be necessary when treating some patients. Dosage may also be affected by the patient's smaller body size.

Chest and rib deformities and scoliosis may compromise breathing. Other risks include fragile dentition, joint stiffness or heart valve disease.

The small stature of a person with moderate to severe OI often determines the choice of equipment. The endotracheal tube size used should be determined by the size of the head instead of the size of the body.

Patients with OI can exhibit increased body temperature during anesthesia and after surgery. The reason for this is unclear but may be related to an increased metabolic rate. The increased temperature is most often not associated with malignant hyperthermia. Precautions such as avoiding the use of warming blankets or heavy drapes are often effective and sufficient. Occasionally ice packs or other cooling measures may be needed.

Some anesthetic agents such as atropine should be avoided because they may exacerbate increased body temperature. In general, anesthesia is safe and well tolerated in children and adults with OI.

### ***Transferring the Patient***

In the operating room, the patient may feel apprehensive about transferring from the stretcher to the operating table. Explain your intended actions and then move the patient slowly. It may be helpful to use a roller when transferring the patient. This will eliminate undue stress on any extremities.

### ***Positioning the Patient***

Positioning the patient for surgery requires awareness of specific needs for the patient by the surgical nurse, anesthesiologist, and surgeon. Skeletal deformities necessitate extra planning and attention. All extremities should be supported and well padded. Soft padding may be needed to prop up bowed legs or to support the patient's curved spine. Keep in mind that the patient's skin is thinner and more prone to bruising than patients without OI. Restraints should be applied after the patient is relaxed.

### ***Intubation***

Intubation can be challenging due to fragile teeth, scoliosis, neck deformity and joint laxity. Care should be taken to avoid hyperextending the neck when inserting an endotracheal tube. Alternative procedures for intubation, such as fiber optics inserted nasally, may be necessary when treating some OI patients. The endotracheal tube size used should be determined by the size of the head instead of the size of the body.



Spinal deformity such as scoliosis or kyphosis may impair pulmonary function. The occurrence of restrictive lung disease and cardiac problems is increased (Herring).

### ***Rodding***

Rod insertion is a common surgical procedure performed on patients with OI. Rodding is most often used to treat children with moderate to severe OI. In teens and adults, rodding and other surgery is usually reserved for difficult fractures that are not healing well or for alignment problems. Rodding is performed to correct long bone deformity or decrease fracture recurrence at a particular site. It is performed more commonly in the lower extremities than upper extremities. The style of rod and the purpose of the surgery will determine the specific procedure. Osteotomies may be performed and wedges cut from the bone to correct deformity. An intramedullary rod is then inserted. Reaming of the medullary cavity may be required. The extremity is immobilized in a cast until union of the bone is achieved. Depending on the style of rod chosen, the rod may need to be replaced as the child grows.

### ***Specific Recommendations for the Recovery Period:***

Based on the diagnosis of OI, the following procedures and precautions are typically followed:

- Obtain only one blood pressure upon arrival to PACU, unless clinical condition requires more frequent monitoring. Use a manual BP cuff. Automatic cuffs can cause fractures.
- Closely monitor airway patency with careful head positioning due to limited range of motion of the head.
- Avoid hyperextension of the neck.
- Administer appropriate fluid hydration according to weight due to tendency for dehydration.
- Closely monitor IV patency to reduce the need to reinsert an IV.
- Monitor pulmonary function closely.
- Support extremities at all times without twisting or hyperextension.
- Use pillows and pads when positioning the patient for comfort.
- Move the patient's body as a whole unit.
- A child in diapers should never be held up by the legs for diaper changes. Two persons should be available to change diapers. If only one person is available for the diaper change, one hand should be placed under the buttocks with the child's legs supported with the

forearm while the diaper is positioned with the other hand.

## **Genetic Basis and Diagnostic Testing for OI**

### **Genetics**

With rare exceptions, OI results from mutations in the type I collagen genes and is considered to be a dominantly inherited disorder. On the basis of a limited number of population surveys, the overall frequency of OI in the general population is about 1 in 20,000. Because some infants die at birth and would not be included in these surveys, the birth incidence is slightly higher, perhaps 1 in 15,000 -18,000 births. In families in which OI occurs in more than one generation with clearly dominant inheritance, the risk of recurrence of OI is 50 percent for each pregnancy.

When parents who have no symptoms of OI have a child with OI, they will inquire about how this occurred in their family and about the risk of recurrence. For the great majority of these families (about 90 percent), their child's OI was caused by a new mutation that took place in the egg or sperm near the time of conception. Their risk of recurrence in subsequent pregnancies is approximately equal to the risk of OI in the general population. In the remainder of these families (about 10 percent), the child's OI results from mosaicism for the mutation in one parent. A mosaic parent has the mutation in some of the cells of their body, including some of the egg or sperm cells. The mosaic parent usually appears to be unaffected or only mildly affected. Parental mosaicism can be determined by genetic testing. For these parents, the risk of subsequent affected children is between 10 percent and 50 percent per pregnancy.

There are very unusual forms of OI that seem to be inherited in a recessive fashion, which means that each parent is a carrier and contributes one altered gene each to their child, who is then affected with OI.

Another aspect of OI genetics is its prevalence in the general population, that is, its occurrence among all living individuals. Individuals with OI will have children of their own; in general, this occurs more frequently at the milder end of the OI spectrum. When prevalence is considered, children with OI who are born into families with OI will constitute a larger proportion of cases with OI. In a recent survey in Finland (Kuurila et al 2000), about 65 percent of individuals with OI were in families where a prior generation was affected and the remaining 35

percent were isolated cases without a family history.

Osteogenesis imperfecta is a disorder of connective tissue. Defects in the structure or quantity of type I collagen cause most cases of OI. Type I collagen is the primary structural protein of bone and skin. It is composed of three chains that are twisted together to form a triple helix. Two of the chains are identical (these are called “alpha 1 chains”,  $\alpha 1$ ). The third chain is similar to the first two but not identical to it (this is called the “alpha 2 chain”,  $\alpha 2$ ). Each of the three chains is made up of uninterrupted repetitions of the amino acid triplet Gly-X-Y, where Gly is glycine, X is often proline, and Y is frequently hydroxyproline. The presence of a glycine at every third position along the chains is crucial for proper folding of the collagen helix inside the cells where it is produced. Glycine is the smallest amino acid and is the only amino acid that can fit in the internal space of the triple helix. Bonds formed between glycine residues on one chain and X-position residues on an adjacent chain are important for the stability of the helix. After the collagen helix is formed in the cells, it is secreted into the matrix and processed into its mature form. The mature collagen helices then spontaneously assemble into bundles of collagen, called fibrils, in the extracellular matrix of bone and skin.

OI is usually caused by a mutation in one of the two genes, either COL1A1 or COL1A2, which code for the  $\alpha 1$  and  $\alpha 2$  chains of type I collagen, respectively. Patients with Types V and VI OI do not have mutations in type I collagen; the gene(s) involved in these conditions is not known. For mutations in type I collagen, there is a general correlation between the type of collagen mutation and the Sillence types. Sillence Type I OI is usually caused by a quantitative defect of the  $\alpha 1$  chain. One copy of the gene does not produce collagen chains so that patients make only half the proper amount of type I collagen. All the collagen made by these patients is of normal structure, it is simply the amount that is reduced. Types II, III and IV are caused by structural mutations in one of the collagen genes. About 85 percent of these mutations are changes that result in the substitution of a larger amino acid for one of the glycine residues that should occur in every third position along the chains. The term used by geneticists for these mutations is “missense mutations”. Subsequently, folding of the collagen helix inside the cell is delayed at the substituting amino acid, allowing time for extra sugar groups to be added to the collagen alpha chains. The remaining 15 percent of collagen structural mutations are more unusual rearrangements.

Identifying the OI-causing mutation contributes to genetic counseling for the family and to OI research, but the mutation is not the only factor

that determines the severity of OI in an individual patient. In some cases, patients with an identical collagen mutation may have phenotypes (clinical features) that differ enough that they are classified into different Sillence types. For optimal clinical care, the key is to treat each patient individually rather than by the “label” of his or her Sillence type or specific mutation.

### ***Diagnostic Testing for OI***

As with all genes in the body, DNA is the basis for inheritance. DNA contains sections that are expressed (exons) and sections that are not expressed (introns). DNA is translated into RNA, which contains only those sections that are expressed. The RNA is then used to make proteins, which are the building blocks for the human body. The protein, RNA, and DNA can all be tested to diagnose OI.

**Biochemical testing of collagen protein:** Biochemical (protein) testing allows researchers to learn about the structure and amount of the collagen protein that the cells of the body are producing. About 85 percent of people with OI will have a positive collagen protein (biochemical) test abnormality. Fifteen percent of cases diagnosed clinically and radiographically as OI will have a negative protein biochemistry test. This test requires a **skin biopsy** to obtain living cells that produce collagen. The punch biopsy, about 1/16 inch diameter, is taken from the arm or leg under idocaine anesthetic. Foreskin taken during circumcision can also be used. The skin cells are grown in a culture medium. The collagen produced by the cells is isolated from both the culture media in which the cells are growing (secreted collagen) and from inside the cell (intracellular collagen). Collagen chains are compared by gel electrophoresis to the collagen chains of control subjects without OI. Patients with OI who have structural defects of collagen often show two populations of chains, one with normal gel migration and one with delayed migration. This results in protein gel bands, which appear wider in OI than in controls, or may even migrate as two distinctly separate bands on the gel. Diagnosis of the collagen quantitative defect of Type I OI is also apparent on gel electrophoresis.

**Sequencing RNA or DNA to Identify the Specific Collagen Mutation:** RNA or DNA sequencing allows researchers to determine the specific change in a person’s genes for type I collagen that causes OI. Either

RNA or DNA testing can locate the mutation that causes OI if they result in changes of amino acid sequence of the protein. For many mutations, both methods are equally sensitive, but the RNA based testing will not identify a mutation if the mutation results in an unstable RNA (premature termination codons). Such mutations are only detectable in the DNA.

**RNA (cDNA)-based Testing:** This approach uses the RNA (complementary DNA) made by the COL1A1 and COL1A2 genes. RNA based testing usually requires a skin biopsy although in some instances enough collagen RNA can be isolated from white cells. The RNA is then copied to make a DNA copy, which is then sequenced in its entirety.

**DNA-based Testing:** DNA sequencing can be performed using a routine blood sample or skin biopsy. Because the collagen genes are moderately large, laboratories do not sequence entire genes. Instead, the genes are tested exon by exon (the expressed portions of genes). In this strategy, regions are amplified using the polymerase chain reaction and then either sequenced directly or tested by a technique such as conformation sensitive gel electrophoresis (CSGE) to test for differences between the two copies of the gene. Only exons that have abnormal CSGE findings are sequenced. This method detects most structural defects of collagen protein (those that cause Types II, III, and IV OI) and also detects chain termination mutations that would cause Type I OI. The DNA-based testing is more likely than the RNA-based testing to detect mutations at exon boundaries. However, some mutations are overlooked because not all mutations cause abnormal CSGE. No functional correlation between mutation and biochemistry is determined in this testing.

**Radiography:** X-rays should be obtained on any child in whom OI is suspected. X-rays can usually confirm the diagnosis and may reveal osteoporosis, bowing of long bones, and vertebral compressions, depending on the severity of the condition. In some children and adults with mild forms, these alterations may be difficult to identify. In addition, X-rays can help identify subclinical or old healing fractures. Lateral X-rays of the skull in infants may show wormian bones which can be a component of

OI. Wormian bones are not seen in all patients with OI, and are not unique to OI.

**Dual Energy X-ray Absorptiometry (DEXA):** DEXA (bone density testing) can be a useful adjunct to clinical examination and diagnosis. However, the bone density must be compared to age and sex matched peers. Z-scores (*not* the t-scores routinely used for adult patients) are essential for analyzing bone densities in children. Generally, a Z-score of  $-1$  to  $+1$  SD is considered within normal range, with 0 being the mean for healthy children of the same age and sex.

**Urine and Blood Tests:** Urine and blood tests other than DNA analysis are not conclusive or diagnostic for OI. They may, however, be used to rule out other conditions such as hypophosphatasia.

### ***Testing for Risk of Recurrence***

Most patients with OI have unique collagen mutations. Approximately 300 OI-causing mutations in type I collagen are currently recorded in the international database. Families with one affected child are often concerned about the possibility of recurrence and should be referred for genetic counseling. Once a specific OI-causing mutation is identified through collagen biopsy or DNA analysis of the affected family member, further tests become possible. The child's biological parents can have DNA testing performed on a blood sample to determine whether one of them is a mosaic carrier for OI. Mosaic carriers may have no symptoms of OI but carry the mutation in a percentage of their cells.

### ***Prenatal Testing***

When OI is present in one of the parents or in a previous child in the family, prenatal testing is often requested. Ultrasound of the fetal skeleton, or amniocentesis or chorionic villus sampling to obtain cells and DNA are the available tests. **Ultrasound**, as early as 16 to 20 weeks gestation, may detect bone deformity. It should be noted that it is extremely difficult to differentiate between Types II and III OI based on ultrasound. **Chorionic villus** sampling can be performed between 10 and 13 weeks of pregnancy. The cultured chorionic villi cells can be used for molecular detection of a previously known mutation or to detect the protein abnormalities previously identified. **Amniocentesis** is useful for molecular detection of previously known mutations, but not for biochemical tests of collagen protein.

## **Research: Experimental Treatments**

### ***Bisphosphonates***

Experimental drugs for OI, including bisphosphonates, are being investigated at multiple centers in the United States and in other countries, either in clinic or clinical research settings. As significant numbers of patients are currently receiving bisphosphonates, the primary care nurse should be aware of the potential benefits and drawbacks.

Bisphosphonates are potent inhibitors of bone resorption (breakdown) and were originally developed as treatment for postmenopausal osteoporosis and hypercalcemia. They currently are approved by the US Food and Drug Administration for the prevention or treatment of osteoporosis and Paget's disease of bone in women and men. As such, they are frequently prescribed "off label" for adults who have OI with symptoms of osteoporosis. In adults, bisphosphonates can stabilize bone density and in many cases increase bone density related to osteoporosis.

In the early 1990's, some investigators began treating children with OI with intravenous pamidronate, a second-generation bisphosphonate (Glorieux, 1998). Reports appeared that pamidronate decreased pain and fracture rate as well as improved mobility and bone density in affected children. Research continues with this drug and the newer IV and oral bisphosphonates. Questions that remain to be answered include long-term side effects as well as impact on bone quality and bone health, the dosing schedule that maximizes benefits and minimizes detrimental effects, and the time to end or cut-back therapy as well as the benefit to patients with milder OI. Potential drawbacks to bisphosphonate administration seem to be emerging from wider studies. Surgeons have reported delayed healing of osteotomies in some cases. There are anecdotal reports of increased bone brittleness and fracture rate after prolonged treatment with bisphosphonates.

### ***Bone Marrow Transplant***

A highly experimental and unproven treatment for OI is bone marrow transplantation. Although articles published from this research suggest a positive effect on growth and fracture rate, there is little data to support these claims. At this time, bone marrow transplantation is not a recommended treatment for OI.

### ***Gene Therapy***

While gene therapy holds promise in theory, the actual application of such therapies is not imminent.

### **Growth Hormone (rGH) Therapy**

Short stature is a significant feature of osteogenesis imperfecta. Individuals with Type I OI tend to be shorter than average for their family, and those with Type III and Type IV also exhibit varying degrees of short stature. Studies of growth hormone administration reported that some children with Type I or IV OI responded to the treatment with increased linear growth. A few children with Type IV OI attained normal height curves. Responders to rGH also experienced positive changes in bone histology and small increases in bone density. Combining growth hormone therapy with bisphosphonates is being investigated.

### **Social Services**

The services that social workers provide can be very valuable for patients with OI and their families. There are many issues involved in caring for a person with OI, such as education, funding for specialized equipment and medical services, and coping with and adjustment to this life-long disorder. Knowledge of the resources available to deal with these issues will greatly benefit families and individuals coping with OI.

Social services can assist with identifying the following resources:

- Hospital and community funded programs for counseling, support and information.
- Early intervention programs for infants and toddlers.
- Public education services for eligible preschool children.
- The federal law, *Individuals with Disabilities Education Act* (IDEA).
- The National Information Center for Children and Youth with Disabilities (NICHY – 1-800-695-0285) and each state's Department of Education, Office of Special Education.
- Each state's Children with Special Health Care Needs Program that provides health and support services to children with special needs and their families from birth to age 21. Eligibility and services vary from state to state. A *Directory of State Title V CSHCN Programs: Eligibility Criteria and Scope of Services* can be accessed at [www.ichp.edu](http://www.ichp.edu)
- Each state's Department of Social Services, Public Health (which may administer some of the programs)
- Osteogenesis Imperfecta Foundation
- Easter Seals



- Family Voices.
- Each state's Vocational Rehabilitation Program
- Mental Health Services
- Independent Living Centers
- Nutrition Counseling
- Medicare, Medicaid and Social Security Information
- Mercy Medical Flight Program

## Transportation

Parents will often ask the nurse about the best way to transport their child in different situations. Equipment for infants and children should meet local requirements for safety, provide head support, be easy to use, and appropriate for the child's size and weight. Commercially available equipment may need to be modified to meet the needs of a smaller than average infant or young child. Because of the child's slow growth the patient will most likely need to remain in a car seat or booster seat much longer than his/her friends. Therefore it is important to be sensitive to the child's feelings.

Some adults with OI also require special accommodations for travel. The use of booster seats, harness style seat belts, and professionally installed tie-downs for wheelchairs may be necessary. Consultation with an experienced occupational therapist may help to determine the best fit and most appropriate equipment.

### **Car Seats**

Car seats are geared to the child's weight and ability to sit up. All car seats should be approved for safety and anchored correctly in the vehicle. It is not safe to place foam padding between the plastic shell and the padded cover. This will compress in the event of a car accident. If a softer surface is required, it is better to use a folded, thin baby blanket. Removable cotton slipcovers are suggested because they are cooler and some children with OI perspire excessively. It is always best to place a car seat in the back seat of the vehicle. Many parents place a label on the top edge of the car seat stating the diagnosis, physician name and phone number, emergency contact phone number, and HANDLE WITH CARE instructions in the event of a car accident.

**Infant Car Seats** are designed for children under 20 pounds in weight. Features to look for include a well-padded harness and a head hugger support pillow. This type of U-shaped pillow is commercially available and is used to position the baby's head at midline. Small rolls

or towels or other padding can be added to hold the child's hips in line. Some infant car seats can be fitted with a contoured foam insert.

**Full Size Car Seats** are designed for children over 20 pounds. Additional features to those already listed include low sides, a 5-point harness and no flip-down bar. Such seats are more easily adapted to children in different types of casts. Examples of infant seats and full size car seats suitable for children with OI include the Snug Seat ([www.snugseat.com](http://www.snugseat.com)) and the Britax Roundabout ([www.britax.com](http://www.britax.com)).

**Booster Seat** laws vary from state to state. Some states have adopted laws requiring booster seats for children age 8-12 who are shorter than 4'9" or weigh less than 60 lbs. Some states are also advising adults of short stature to consider using a booster seat in private vehicles. Booster seats offer significant protection to the passenger and their use is recommended. There are two types of booster seats: high backs and backless. Both can be used in any vehicle equipped with lap-shoulder belts if the passenger is over 40 pounds. A backless seat may place the head above the top of the car seat. If that is the case it is recommended to use a high back booster to safely support the head.

### ***Transporting a Child in a Cast***

Parents should discuss different cast options with their physician prior to surgery to allow for adequate preparation to bring the child home from the hospital. Any time a child is in a spica cast or long leg cast, especially after a rodding surgery, special car seat arrangements may be needed. A standard car seat can be used if it can be set in a reclining position that still allows for easy entry and exit. If that is not possible, several manufacturers make child size car seats that are especially adapted to accommodate spica casts or braces. In many communities, the Easter Seals organization or children's hospital have programs to provide rental or loan of these seats to families. The seats can also be purchased or rented from a local durable medical equipment company, but may need to be ordered in advance. A prescription from the physician is usually required for a spica car seat. Some insurance companies provide coverage of at least part of the purchase or rental cost. Older children who are too large for a car seat may require the use of a vest type restraint that allows them to safely recline on the back seat. The E-Z-On Vest Company (800-323-6598 or [www.ezonpro.com](http://www.ezonpro.com)) sells

commercially available vests that meet this need.

It is advised that parents become familiar with the mechanics of the car seat before discharge day. A child in a cast is awkward and heavy to handle. By using good body mechanics, the parents will avoid injury to themselves or additional injury to their child.

Pain management options should be discussed with the physician during the discharge planning period. Administering a dose of pain medication prior to the trip home may allow maximal comfort for the child while riding in the car. Additional support and comfort can be added to the seat by adding soft padding around the child.

### ***Other Equipment***

**Strollers** are an important piece of equipment for any child. For the child with OI, the following features should be considered when purchasing a stroller: light weight; sturdy; easy to fold; adjustable seat positions allowing reclining, semi-reclining and upright sitting; support for the spine and head; and easy entry and exit (no leg holes or fixed bar across the front). It can be very helpful if the stroller is wide enough to accommodate casts. Strollers that have a good suspension and swivel wheels provide a smoother ride than other models.

### ***Travel by Airplane***

If it is necessary to travel by air to receive medical treatment in another city, families and adult patients should be informed about the various Mercy Medical programs that function in each state to provide air transportation. If the patient/family is using a commercial airline, they should inform the airline prior to the departure date about any special needs and become informed about rules related to traveling with oxygen, wheelchairs or walkers.

### ***Public Transportation***

Children and adults with OI who use public transportation (such as city buses, school buses and taxi cabs) should be made aware of some safety concerns. Some communities require referral from the physician to gain access to para-transit programs.

The patient/parent should look for appropriate use of wheelchair tie-downs, avoid riding in the back of a bus, choose to ride in the back seat of a taxi or other passenger vehicle, and wear seat belts. Harness style seat belts are available for installation in some school buses. The child with OI should be seated in a middle seat of the school bus to reduce "bouncing" when the bus travels on rough surfaces. These concerns should be discussed with the healthcare provider.

## **Air bags**

Air bags in automobiles may present a risk of injury to drivers and passengers who have OI. If the driver must sit closer than 10 inches from the steering wheel, an on-off switch can be installed to allow the air bag to be manually disabled. Any decision to disconnect an air bag needs to be discussed between the person with OI and his/her physician. It is advisable to disconnect the air bag only when the physician feels that injury from the air bag is a greater risk than injury from hitting the steering wheel, dashboard, or windshield in the event of an accident. Injury from hitting these areas can occur even with the use of seat belts. Newer car models have air bags that deploy with less force than older models. The National Highway Traffic Safety Administration (NHTSA) provides the form “Request for an Air Bag On-Off Switch” and the accompanying brochure, *On-Off Switches: Information for an Informed Decision*. This form and brochure are available at: NHTSA website [www.nhtsa.dot.gov/airbags](http://www.nhtsa.dot.gov/airbags), NHTSA hotline 1-800-424-9393, AAA Clubs, and State Motor Vehicle Departments.

## **Legal Responsibility**

The nurse who is new to caring for a patient with OI may have concerns about legal liability should the patient receive an injury while in the nurse’s care. As in any similar situation, it is important for the nurse to be fully informed about the hospital or employer’s guidelines. It is always advisable to cultivate a positive relationship with the patient and the patient’s family by making a good faith effort to understand the special needs of the OI patient and to be attentive to information provided by the patient, parent or spouse.

## Appendix 1

### Quick Tips: Caring for the Patient with Osteogenesis Imperfecta

#### General:

- Enlist parent or adult patient support when caring for a person with OI.
- Use pediatric-sized equipment as indicated for adolescents and adults with OI who are short statured.
- It is preferable to use manual BP cuffs. Use caution if the arm has repeatedly fractured or has a bowing deformity. Bowing of a limb may result in a higher than expected BP.
- Insertion of IVs may require additional stabilization of the skin over the insertion site. Be aware that the patient's skin may be more thin and fragile than that of patients without OI.
- Short stature may affect the appropriate dosage of medication. Weight, more than age, should be taken into consideration.
- Do not rely on the patient's appearance to indicate the patient's physical or intellectual age.
- Patients may have a higher baseline temperature and may perspire more/be more sensitive to warm temperatures than other patients. Fever, however, should not be dismissed.
- If a patient is self-splinting an extremity, it may indicate a fracture. However, the patient may not show outward signs of pain at the time a fracture occurs.
- Fractures may not be immediately evident on x-ray.
- Measure lengths instead of heights for patients who cannot stand. Leg lengths may differ. Length should be measured on both sides of the body.
- Late fontanel closure is seen in some patients. The fontanels may remain open until age 3 or 4 years.
- Fractures can occur with a remarkable lack of force. Patients may fracture due to a sneeze, standing on tiptoes, or even by turning a page in a book.
- Address the patient at their height by crouching, kneeling, or sitting.

**Handling:**

- Do not underestimate the fragility of patients with OI; patients with mild OI may have few visible signs of their fragility.
- Never twist, jerk, or bend a limb.
- Head, trunk and buttocks should be evenly supported when lifting a baby.
- When handling a patient with OI regardless of age, move in a slow, methodical and gentle manner.
- Listen to the patient/parent for assistance with safe handling.
- Do not grab the ankles when changing a diaper. Lift with one hand under the child's bottom.
- Do not attempt to straighten a bowed limb or try to force a contracted joint to straighten.
- Parents may prefer to wrap or splint the child's fracture themselves, instead of having the fractured bone casted. However, this warrants good judgment and ability of the parent to splint/wrap the fracture properly.
- Signage indicating the diagnosis of OI and "fragile bones" should be placed on the child's bed, wheel chair, and hospital chart.
- Delayed development of head control may be complicated by a relative macrocephaly. Care and caution are advised when supporting the child's head.
- Avoid bouncing or sudden movements when handling the patient.

Sillence Classifications of OI

<b>Type</b>	<b>Features</b>	<b>Inheritance</b>
I	Stature is normal or slightly shorter than average compared to unaffected members of the family. Little or no deformity of extremities, blue sclera, hearing loss in 50% of families. Further subdivided into Types I-A & I-B based on absence (A) or presence (B) of dentinogenesis imperfecta. Dentinogenesis imperfecta is rare.	Autosomal dominant
II	Lethal in the perinatal period; minimal cranial mineralization, beaded ribs, compressed femurs, marked long bone deformity, platyspondyly (vertebral compressions). Sclera dark blue/gray.	Autosomal dominant (new mutations) Parental mosaicism
III	Very short stature. Progressive deformation of long bones, usually with moderate deformity present at birth. Scleral hue varies, often lightening with age. Potential for hearing loss. Dentinogenesis imperfecta common, but not present in all patients.	Autosomal dominant Autosomal recessive (extremely rare) Parental mosaicism
IV	Variable short stature and mild to moderate bone deformity. White or blue sclera. Hearing loss occurs in some families. Further subdivided into Types IV-A and IV-B based on absence (A) or presence (B) of dentinogenesis imperfecta. Dentinogenesis imperfecta common.	Autosomal dominant Parental mosaicism

## Appendix 3

### Glossary

**Allele** - One of the two copies of each gene containing specific inheritable characteristics.

**Autosomal** - The gene for the disorder is not on a sex chromosome (X or Y). Indicates that the abnormal gene can affect males or females equally.

**Basilar invagination** - Also referred to as Basilar Impression (BI). It features upward protrusion of the top of the spine into the base of a soft skull. It can result in neurological complications that are potentially very serious. Symptoms can include headache, double vision, imbalance and arm or leg weakness. About 50 percent of people with Type III or IV OI have moderate or severe BI.

**Chorionic villus sampling (CVS)** - Technique used in prenatal diagnosis. Chorion cells, which are found on the wall of the uterus, are collected from the pregnant mother. These cells have the same origin as the fetal cells and can be analyzed to detect certain fetal abnormalities including OI.

**Collagen** – A fibrous insoluble protein found in the connective tissue, including skin, bone, ligaments and cartilage. Collagen represents about 30 percent of the total body protein. There are many types of collagen. Defects of type I collagen are known to cause OI.

**Cor pulmonale** – Hypertrophy or failure of the right ventricle resulting from disorders of the lungs, pulmonary vessels, or chest wall.

**Dentinogenesis imperfecta** - Hereditary aplasia or hypoplasia of the enamel and dentin of a tooth. Characterized by translucent gray to yellow brown teeth involving both deciduous and permanent teeth. The enamel fractures easily leaving exposed dentin which undergoes rapid attrition. Dentinogenesis imperfecta can be seen in patients with osteogenesis imperfecta or can be caused by a separate inherited autosomal dominant trait.

**Dominant** – Term used to describe a genetic disorder such as OI that is caused by a single abnormal gene. This gene can be inherited from the mother or the father or be the result of a spontaneous mutation.

**Genotype** - The genetic constitution of an individual.



**Heterogeneous** - Composed of dissimilar or unlike parts.

**Histologic** – Study of the microscopic structure of tissue.

**Hydrocephalus** – The increased accumulation of cerebrospinal fluid within the cerebral ventricles results from interference with normal circulation and with absorption of the fluid.

**Hypertrophic** – An abnormal increase in bulk of a body part, not related to tumor formation.

**Kyphoscoliosis** - Kyphosis, curving forward or a hump-backed or bent deformity of the spine, combined with scoliosis, a lateral curvature of the spine. Congestive heart failure is sometimes an eventual complication of severe deformity.

**Mosaicism**- A rare genetic situation when one parent has an OI mutation in a percentage of the cells in his or her body, including the reproductive cells that give rise to his or her sperm or eggs. In these cases, there is a possibility that the parents will have more than one child with OI. The mosaic parent may be totally unaffected or have only mild symptoms.

**Osteopenia** — Reduced bone mass; decreased calcification or bone density. It does not imply a cause or specific diagnosis.

**Osteopetrosis** – Hereditary condition characterized by excessive calcification of bones causing spontaneous fractures and marble-like appearance. Also called marble bone disease.

**Osteoporosis** - Condition of diminished amount of bone tissue, without respect to cause.

**Osteotomy** – Surgically cutting through a bone.

**Pectus carinatum** - The flattening of the chest on either side with forward projection of the sternum resembling the keel of a boat.

**Pectus excavatum** - A hollow at the lower part of the chest caused by a backward displacement of the xiphoid cartilage.

**Phenotype** – The physical appearance of an individual.

**Recessive** - An individual carries an altered gene that will not affect the individual. However, when two carriers of the same altered gene have

children, each pregnancy carries a 25 percent chance of an affected child who has inherited two altered genes.

**Sillence** - Dr. David Sillence; Physician and researcher based in Australia who developed the Type I, Type II, Type III and Type IV system of categorization currently in use. These four classifications combine clinical symptoms with genetic components. The Sillence Classification system has been generally accepted since 1979.

**Syringohydromyelia** - The presence in the spinal cord of longitudinal cavities lined by dense tissue which are not caused by vascular insufficiency. Clinically, pain and paresthesia followed by muscular atrophy of the hands and arms is seen but tactile sensation is preserved. Later, spastic paralysis of the lower extremities and scoliosis of the lumbar spine may occur.

**Type I collagen** - The major structural protein which functions as a significant part of the underlying structure of bone, ligaments, skin and other connective tissue.

**Wormian bones** – Small, irregular bones in the cranial structure that are apparent on X-ray. Resembles the appearance of a cracked, dried-up lake bed. Wormian bones are not considered a “symptom” of OI (they cause no difficulty) but are a common finding in people with OI. Wormian bones also occur in other disorders.

## Appendix 4

### References and Resources

#### ***Introduction / Basic Information / Types of OI***

Dawson PA, Marini JC. Chapter 5: Osteogenesis Imperfecta. In: Econs MJ, ed. *The Genetics of Osteoporosis and Metabolic Bone Disease*. New Jersey: The Humana Press, Inc.; 2000; 75-94.

Glorieux FH. Bisphosphonate Therapy for Severe Osteogenesis Imperfecta. *Journal of Pediatric Endocrinology & Metabolism*. 2000; 13: 989-992.

Glorieux FH, Rauch F, Plotkin H, Ward L, Travers R, Roughley PH, Travers R. Osteogenesis Imperfecta Type VI: A Form of Brittle Bone Disease with a Mineralization Defect. *Journal of Bone and Mineral Research*. 2002; 17: 30-38.

Kuurila K, Grenman R, Johansson R, Kaitila I. Hearing Loss in Children with Osteogenesis Imperfecta. *European Journal of Pediatrics*. 2000; 159: 515-519.

Marini JC. Chapter 44: Heritable Collagen Disorders. In: Klippel J, Dieppe P, eds. *Rheumatology*. 2<sup>nd</sup> edition. London: Gower; 1998.

Marini JC. Chapter 704: Osteogenesis Imperfecta. In: Behrman, ed. *Nelson's Textbook of Pediatrics* 1999: 2128-2130.

Sillence DO, Senn A, Danks DM. Genetic Heterogeneity in Osteogenesis Imperfecta. *Journal of Medical Genetics*. 1979; 16: 101-116.

Silverwood B. Osteogenesis Imperfecta: Care and Management. *Paediatric Nursing*. 2001; 13(3): 38-42.

#### ***Diagnosis***

Contact the Osteogenesis Imperfecta Foundation to obtain contact information for centers which perform **Collagen Biopsy** or **DNA Analysis**. Testing is available on a fee for service basis but also may be provided to participants in clinical research trials.

#### ***Primary Care / Nutrition / Medical Procedures***

American Academy of Pediatrics, American Academy of Family Physicians, American College of Physicians-American Society of

Internal Medicine. A Consensus Statement on Health Care Transitions for Young Adults with Special Health Care Needs. *Pediatrics*. 2003;110(6):1304-1306.

American Academy of Pediatrics web site: [www.aap.org](http://www.aap.org).

American Dietetic Association web site: [www.eatright.org](http://www.eatright.org).

Blum RW. Introduction. *Pediatrics*. 2003; 110(6): 1301-1303.

Kelly AM, Kratz B, Bielski M, Rinehart PM. Implementing Transitions for Youth with Complex Chronic Conditions Using the Medical Home Model. *Pediatrics*. 2003; 110(6): 1322-1327.

Reiss J, Gibson R. Health Care Transition: Destinations Unknown. *Pediatrics*. 2003; 110(6): 1307-1314.

Sewell RD, Steinberg MA. Chest compressions in an Infant with Osteogenesis Imperfecta Type II: No New Rib Fractures. *Pediatrics*. 2000; 106(5): 71.

Sillence DO, Senn A, Danks DM. Genetic Heterogeneity in Osteogenesis Imperfecta. *Journal of Medical Genetics*. 1979; 16: 101-116.

Scal P. Transition for Youth with Chronic Conditions: Primary Care Physicians' Approaches. *Pediatrics*, 2003; 110(6); 1315-1321.

White PH. Access to Health Care: Health Insurance Considerations for Young Adults with Special Health Care Needs/Disabilities. *Pediatrics*. 2003; 110(6): 1328-1335.

### ***Emergency Department***

Marlow A, Pepin MG, Byers PH. Testing for Osteogenesis Imperfecta in Cases of Suspected Non-Accidental Injury. *Journal of Medical Genetics*. 2002; 39: 382-6.

Wardinsky TD, Vizcarrondo FE, Cruz BK. The Mistaken Diagnosis of Child Abuse: A Three-Year USAF Medical Center Analysis and Literature Review. *Military Medicine*. 1995; 160: 15-20.

### ***Surgical Services***

Chapman MW, ed. *Chapman's Orthopaedic Surgery*. 3<sup>rd</sup> ed., vol. 4. Philadelphia, Pennsylvania: Lippincott Williams & Wilkins; 2001. 4579p.

Herring JA, ed. *Tachdjian's Pediatric Orthopaedics*, 3<sup>rd</sup> ed., vol. 3. Philadelphia, Pennsylvania: W.B. Saunders Company; 2002.  
Maher AB, Salmond SW, Pellino TA. *Orthopaedic Nursing*. Philadelphia, Pennsylvania: W. B. Saunders Company, 1994.

### **Genetic Basis and Diagnostic Testing for OI**

Kuurila K, Grenman R, Johansson R, Kaitila I. Hearing Loss in Children with Osteogenesis Imperfecta. *European Journal of Pediatrics*. 2000; 159: 515-519.

### **Research: Experimental Treatments**

Glorieux FH, Bishop NJ, Plotkin H, Chabot G, Lanoue G, Travers R. Cyclic Administration of Pamidronate in Children with Severe Osteogenesis Imperfecta. *New England Journal of Medicine*. 1998; 339(14): 947-952.

Marini JC, Hopkins, E, Glorieux FH, Chrousos GP, Reynolds, JC, Gundberg CM, Reing CM. Positive Linear Growth and Bone Responses to Growth Hormone Treatment in Children with Types III and IV Osteogenesis Imperfecta: High Predictive Value of the Carboxyterminal Propeptide of Type I Procollagen. *Journal of Bone and Mineral Research*. 2003; 18(2): 237-243.

Whyte MP, Wenkert D, Clements KL, CmAlister, WH, Mumm, S. Bisphosphonate-Induced Osteopetrosis. *The New England Journal of Medicine*. 2003; 349: 457-63.

### **Social Services**

Family Voices at [www.familyvoices.org](http://www.familyvoices.org)  
Easter Seals at [www.Easter-Seals.org](http://www.Easter-Seals.org)  
Osteogenesis Imperfecta Foundation at [www.oif.org](http://www.oif.org)  
NICHCY (National Information Center for Children and Youth with Disabilities) at [www.nichcy.org](http://www.nichcy.org)

### **Transportation**

National Patient Travel Center/Mercy Medical Flights at [www.patienttravel.org](http://www.patienttravel.org), or telephone 800-296-1217

## Appendix 5

### Resources from the OI Foundation

The OI Foundation is the premiere provider of credible, accurate, medically-verified information about osteogenesis imperfecta. Information about additional programs and support for the OI community can be found at [www.oif.org](http://www.oif.org) or by calling (800) 981-2663.

Many items can be viewed and/or printed from the OI Foundation web site, [www.oif.org](http://www.oif.org). All items can be ordered from the OI Foundation through the web site store or by contacting the OI Foundation by telephone 301-947-0083 or by e-mail [bonelink@oif.org](mailto:bonelink@oif.org). New materials are added on a regular basis. Prices are subject to change

#### ***Books, Videos and Pamphlets***

##### ***Growing Up with OI: A Guide for Families & Caregivers (book)***

Addresses the most common questions parents, family members, and caregivers have about raising a child with OI. The focus is on maximizing a child's abilities and proactive problem solving. The book covers the medical aspects of OI, as well as the emotional, financial, and relationship challenges that families living with OI face. Chapters are written by people with OI, their parents, and medical professionals.



##### ***A Guide for Children (book)***

A guide especially for elementary school-aged children, it focuses on the same issues as the adult version. It encourages children to focus on their strengths and abilities, and provides problem-solving advice for challenges they may face.

Price: \$10 individually;  
Both books for \$17

##### ***Caring for Infants and Children with OI (booklet)***

Covers the basics of caring for a child with OI from birth to 3 years old. It includes specific examples and advice regarding handling, adaptive equipment, medical treatments, education, and the emotional issues involved in raising a child with OI. One of the Foundation's most popular resources, it is a companion to the video *You Are Not Alone*.

Price: FREE

### ***You Are Not Alone (video)***

A 15-minute video featuring parents discussing the emotional and practical concerns of caring for a child with OI. It provides both practical tips (such as how to change a diaper or carry a child with OI) and candid accounts of the challenges and rewards of parenting a child with OI. It is an excellent companion to the *Caring for Infants and Children with Osteogenesis Imperfecta* booklet. (Available with open captions.)

Price: \$5

### ***Managing Osteogenesis Imperfecta: A Medical Manual (book)***

Written to provide physicians and other medical professionals with a basic understanding of OI, this book is also useful for parents and adults with OI who want to be more proactive and better understand medical issues. Authored by medical professionals with extensive knowledge and experience with OI.

Price: \$20

### ***Therapeutic Strategies for OI: A Guide for Physical and Occupational Therapists (booklet)***

This 14-page photo-illustrated booklet is intended for medical professionals or for families to use as a resource while working with a medical professional. The book is compiled from information from PTs, OTs and physicians familiar with OI. Sections include basic information about the disorder, the role of physical and occupational therapy in managing OI, safe handling of children and adults with OI, and specific strategies for safe, successful therapy for patients with OI.

Price: FREE

### ***Osteogenesis Imperfecta: A Guide for Medical Professionals, Individuals, & Families (booklet)***

Basic information about the types of OI, inheritance, diagnosis, and treatment. Available as an individual booklet or as part of a information display kit.

Price: FREE

### ***Going Places (video & discussion guide)***

*Going Places* follows Blair Smith, a ninth-grade student with OI through a day of classes, extracurricular activities, shopping at the mall, and spending time with her family. Blair discusses the impact OI has on her life, including accommodations that help her fully participate in school, friendships, plans for an independent future, and some of the ways OI affects her daily routine. The 15-minute video is suitable for pre-teens and teens, whether they have OI or have a friend or classmate with OI. Each video comes with 25 copies of a discussion guide with talking points and questions to stimulate group discussion in a classroom or youth group.

Price: \$5

### ***Plan for Success: An Educator's Guide to Students with OI (video & booklet)***

A 15-minute video that guides educators and parents through planning steps that will help children with OI to fully participate in all school activities. The video comes with a complementary booklet for educators and parents that provides detailed information on applicable education laws and requirements, adapted physical education, mobility accommodations, overcoming architectural barriers, what to do when a fracture occurs at school, and how educators can help a student's peers understand OI.



Price: \$5 for video & 10 booklets;  
\$1/per booklet for more than 10  
Booklet only: FREE



## ***Free Fact Sheets***

Bone Densitometry in Children and Adults  
Child Abuse  
Is This an Abused Child?  
Constipation  
Dental Care for Persons with OI  
Education  
Emergency Department Management of OI  
Fast Facts on Osteogenesis Imperfecta  
Fracture Management  
Genetics  
Hearing Loss  
Hearing Loss and Bone Disorders  
Hypophosphatasia  
Maintaining Health During the Adult Years  
Medical Research/Clinical Trials  
Novel Forms of OI: Types V and VI  
Nutrition  
Osteoporosis  
What People with OI Need to Know about Osteoporosis  
Pain Management  
Planning for Post Surgical Care for Children with OI  
Obstetric Considerations for Women Without OI  
Pregnancy Considerations for Women with OI  
Psychosocial Needs of the Family  
Rodding Surgery  
Surgical Considerations  
Talking to Your Orthopedist: A Guide for People with OI  
Talking to Your Primary Care Physician: A Guide for People  
with OI  
Type I OI: Understanding the Mildest Form of OI  
Understanding the Structure of Bone in OI

*Visit*

**www.oif.org**

*to order OI Foundation Resources*

Many items can be downloaded directly from the site. Credit card orders are processed and shipped with 72 hours.

*The opinions and recommendations in this booklet are those of the authors and do not necessarily reflect the official position or policies of the Osteogenesis Imperfecta Foundation. The Osteogenesis Imperfecta Foundation and its medical advisors have reviewed the material and have deemed it to be medically accurate in substance at the time of publication.*

*The Osteogenesis Imperfecta Foundation and the authors of this book strongly encourage consulting with qualified medical professionals before making any changes to a health care regimen.*

***This publication was supported by:***

**National Institutes of Health**

Osteoporosis & Related Bone Diseases ~ National Resource Center  
1232 22nd Street NW, Washington, DC 20037-1292  
Phone: (800) 624-BONE or (202) 223-0344  
Fax: (202) 293-2356, TTY: (202) 466-4315  
E-mail: [orbdnrc@nof.org](mailto:orbdnrc@nof.org) Internet: [www.osteoo.org](http://www.osteoo.org)

The National Resource Center is supported by the National Institute of Arthritis and Musculoskeletal and Skin Diseases with contributions from the National Institute of Child Health and Human Development, National Institute of Dental and Craniofacial Research, National Institute of Environmental Health Sciences, NIH Office of Research on Women's Health, HHS Office on Women's Health, and the National Institute on Aging.

The Resource Center is operated by the National Osteoporosis Foundation, in collaboration with the Paget Foundation and the Osteogenesis Imperfecta Foundation.

***and by:***

**American Legion Child Welfare Foundation**

P.O. Box 1055, Indianapolis, IN 46206  
Phone: (317) 630-1202 Internet: [www.cfc-inc.org](http://www.cfc-inc.org)



**Osteogenesis Imperfecta Foundation**

804 W. Diamond Avenue, Suite 210  
Gaithersburg, Maryland 20878  
Phone: (800) 981-2663 or (301) 947-0083  
Fax: (301) 947-0456  
E-mail: [bonelink@oif.org](mailto:bonelink@oif.org)  
Internet: [www.oif.org](http://www.oif.org)

